

Surgical treatment of acute and chronic acromioclavicular dislocation Tossy type III and V using the Hook Plate

Samir EJAM, Thomas LIND, Boe FALKENBERG

From the University Hospital of Hilleroed and the University Hospital of Roskilde- Koege, Denmark

We treated 16 patients with acute and chronic acromioclavicular dislocations type III and V by open reduction and fixation using a Hook plate (AO). Plate removal was performed 7 months later on average (range 3½ - 13). A clinical and radiological follow-up was performed after a mean time interval of 29 months (range, 11-40) from the date of plate removal. The L'Insalata scoring system was used to compare the function of the injured shoulder before operation and after removal of the hook plate. Constant's score was used to evaluate the operated shoulder after the removal of the hook plate. Complications were limited and the overall results were excellent.

Keywords: acromioclavicular dislocation; hook plate.

INTRODUCTION

There are still diverging opinions regarding the treatment of acute acromioclavicular dislocations (6,9,12). Several different methods of surgical treatment, some of them technically demanding, have been evaluated, and the results are not uniformly good (1,3-6,10,12). Because there is a tendency to treat these lesions conservatively, we also encounter patients with functional impairment and pain due to chronic dislocations. The aim of the study was to evaluate the outcome of surgical treatment of acute and chronic acromioclavicular dislocations Tossy type III and V using acromioclavicular ligament reconstruction and fixation with

a Hook Plate, without coracoclavicular ligament reconstruction.

PATIENTS AND METHOD

In the period 1999 – 2003, we used the Hook plate for fixation of isolated acromioclavicular dislocations in 16 patients. All were males, with an average age of 38 years (range, 21-56). None of the patients had a history of previous injuries to the affected shoulder. Thirteen patients had a physically demanding occupation, 2 patients had office work and one did not work. The mechanism of injury was direct in 13 patients and indirect in two patients. One patient could not describe the injury mechanism. The dominant arm was injured in 8 patients.

Thirteen patients had type III dislocations (fig 1) and three were diagnosed as type V dislocations. Six patients were operated within 4 weeks following injury, while 10 patients underwent delayed operations after a mean period of 59 weeks (range, 23-158) after injury. The

- Samir Ejam, MD, Orthopaedic Registrar.
- Thomas Lind, MD, Consultant Orthopaedic Surgeon. *University Hospital of Hilleroed, Denmark.*
- Boe Falkenberg, MD, Consultant Orthopaedic surgeon. *University Hospital of Roskilde- Koege, Denmark.*

Correspondence: Samir Ejam, Orthopaedic Registrar, Department of Orthopaedic Surgery, Amager Hospital, Italiensvej 1, 2300 Copenhagen, Denmark.

E-mail: ssa313@yahoo.com

© 2008, Acta Orthopædica Belgica.

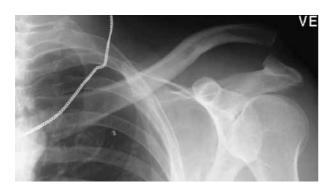

Fig. 1. — Preoperative radiograph showing acromicelavicular joint dislocation type III (case nr. 3 in the table).

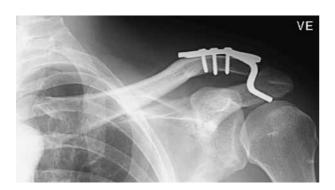

Fig. 2. — Postoperative radiograph of the same patient showing reposition of the acromioclavicular joint and fixation with a hook plate.

operation was performed in a beach chair position; through a transverse skin incision following the lateral third of the clavicle, a muscular split was done and the lateral part of the clavicle, the medial part of the acromion and the acromioclavicular joint (in some cases) were exposed. All or part of the meniscus was removed if it was injured, and osteophytes were removed if present. The dislocated acromioclavicular joint was reduced and fixed using a hook plate with appropriate offset (15-18 mm) (fig 2). The articular capsule including the acromioclavicular ligaments were reconstructed and sutured with zero Dexon suture material. No coracoclavicular ligament reconstruction was attempted.

The mean hospital stay was 2 days. The arm was immobilized in a sling for 1-2 weeks. Passive and active shoulder motion was encouraged as soon as the pain level allowed, and all patients were offered physiotherapy for 5 weeks.

All patients had the hook plate removed (fig 3) after a mean period of 7 months (range, $3\frac{1}{2}$ -13). The hook plate removal was done as a one-day surgery.

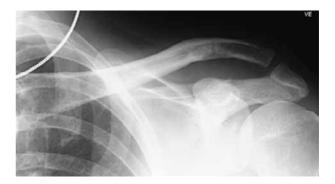

Fig. 3. — Radiograph of the same patient showing sustained reposition of the acromioclavicular joint 31 months after hook plate removal.

The mean follow-up period was 29 months (range, 11-40) following plate removal. The evaluations described by L'Insalata *et al.* in 1997 (7) and Constant and Murley in 1987 (2) were used to evaluate the operated shoulder of the 16 patients (table I). Mann Whitney test was used to measure the statistical differences.

RESULTS

L'Insalata and Constant scores at follow-up showed that the overall assessment was satisfying. The mean L'Insalata score was 2.1 preoperatively and 8.6 at the time of evaluation, and the mean Constant score at evaluation time was 95. L'Insalata scores pre- and postoperatively showed a marked improvement in the general as well as the specific domains (fig 4). There were no statistical differences between the results of acute and late operations (table I/E). Age did not affect the operative results. Patients older than 40 years improved with no significant difference compared to patients younger than 40 years.

All patients had some degree of pain or discomfort with the hook plate in place and 38% (6 patients) had impaired abduction (table I). These signs and symptoms were relieved on removal of the plate.

One patient had superficial wound infection treated with relevant antibiotics (table I – patient nr. 2).

In two patients a subluxation of the clavicle was present after removal of the plate. This did not

HOOK PLATE 443

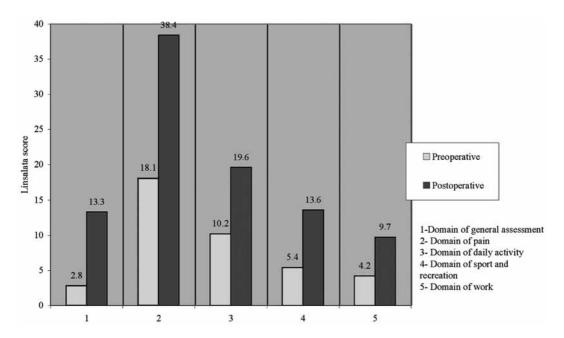

Fig. 4. — Detailed L'Insalata score of the injured shoulders in 16 patients with AC joint dislocations (Tossy III and V) before and after surgical treatment with the Hook Plate.

affect the outcome (L'Insalata 86 and 96, Constant 93 and 93 subsequently) (table I – patients nr. 6 and 12).

One patient had a displacement of the hook plate superiorly while he was doing pushups $3^{1}/_{2}$ months postoperatively. The plate was immediately removed and the patient thereafter did well, scoring 89 and 100 (table I, patient nr. 8).

DISCUSSION

Many types of operative procedures have been used to treat acromioclavicular dislocations, and the results have varied (1,3-6,10,12). We have tried to use a relatively simple method to restore the biomechanics of the shoulder girdle, and the results appear satisfying compared with other procedures

Some controversy still exists regarding treatment options. The problem seems to be to select the patients for primary operation and we still see patients with untreated type V lesions. This

material shows that it is safe to treat even chronic lesions and it seems as if the results are comparable to those acutely treated.

Some authors did not find it necessary to remove the implant (3). We think that this is crucial to regain full range of motion and avoid residual pain. Clavicular fracture at the medial end of the retained implant following a low-energy fall has been reported in the literature (8). Impairment of shoulder movement has also been reported following other types of operations, due to metal devices used to fix the acromioclavicular joint (6).

Sim *et al* in 1995 (11) previously reported dislocation of the Hook Plate. We had one case of dislocation precipitated by a combination of poor placement of the hook and too aggressive rehabilitation. It is important that the hook is placed in its full length inferior to acromion. In some patients with minor lateral fractures or avulsions or slight osteolysis, the acromioclavicular gap can be widened thereby creating a risk of placing the hook too far medially.

Table I. — 16 cases of acute and chronic Tossy III and V acromioclavicular dislocations and results of operative treatment with Hook Plate

	•		10	0	6)	~	0	0	0	~	, c	~		,	0	10	
M	66	96	95	100	92	93	100	100	100	93	96	93	84	98	100	95	score score
Г	26	100	91	96	86	98	100	68	100	76	26	96	95	95	81	93	months insalata s Insalata
K	43	22	42	27	48	4	27	39	27	63	99	28	42	57	33	41	J: Follow up time/ months K: Preoperative L'Insalata score L: Postoperative L'Insalata score M: Postoperative Constant score
J	33	23	29	30	25	20	15	13	11	40	36	39	38	39	37	40	: Follow : Follow : Preope : Postop A : Postop
I	None	None	None	None	None	Displacement of the lat. end of the clavicle	None	None	None	None	None	Displacement of the lat. end of the clavicle	None	None	None	None	
Н	8	9	7	5	9	7	9	31/2	9	9	9	13	6	12	S	9	val of Ho ation with plate rem
5	Full ROM without discomfort	Limited abduction to 120°	Full ROM without discomfort	Limited abduction to 160°	Pain at full abduction	Limited abduction to 120°	Pain at full abduction	Limited abduction to 120°	Pain at full abduction	Limited abduction to 120°	Pain at full abduction	Limited abduction to 160°	Pain at full abduction	Full ROM without discomfort	Full ROM without discomfort	Full ROM without discomfort	G: ROM before removal of Hook Plate H: Months of joint fixation with hook plate. I: Complications after plate removal
Ā	None	Superficial skin infection	None	None	None	None	None	Hook plate lat. dislocation	None	None	None	None	None	None	None	None	rgery
囝	4	54	8	74	6	158	6	24	6	6	27	54	29	75	23	75	or operation injury to surgery ns
D	Pain and discomfort	Pain	Pain and discomfort	Weak shoulder	Pain and discomfort	Pain	Pain and discomfort	Weak shoulder	Pain and discomfort	Pain and discomfort	Pain	Pain	Weak shoulder	Pain	Weak shoulder	Pain	D: Indication for operation E: Weeks from injury to sur F: Complications
၁	Ш	Ш	III	III	III	Ш	III	III	III	>	>	>	Ш	III	Ш	Ш	
В	46	21	24	56	42	36	36	41	4	50	51	30	32	35	28	33	A : Patients B : Age (years) C : Grade of injury
A	1	2	С	4	v	9	7	∞	6	10	111	12	13	41	15	16	A : Patients B : Age (years) C : Grade of in

HOOK PLATE 445

The overall results indicate that this procedure is safe and relatively simple. It can be offered to patients with acute as well as chronic dislocations.

REFERENCES

- **1. Bricher HP, Julkw M., Thur C.** Reconstruction of chronic acromical acromical initial dislocation (Rockwood III-V) using the modified Weaver-Dunn method. *Swiss Surg* 1996: 2: 46-50.
- Constant CR, Murley AHG. A clinical method of functional assessment of the shoulder. Clin Orthop 1987; 214: 160-164
- **3. Faraj AA, Ketzer B.** The use of hook plate in the management of acromioclavicular injuries. *Acta Orthop Belg* 2001; 67: 448-451.
- **4. Kawabe N, Watanabe R, Sato M.** Treatment of complete acromioclavicular separation by coracoacromial ligament transfer. *Clin Orthop* 1984; 185: 222-227.
- **5. Kutschera HP, Kotz R.** Bone- ligament transfer of coracoacromial ligament for acromioclavicular dislocation. *Acta Orthop Scand* 1997; 68: 246-248.

Larsen E, Bjerg-Nielsen A. Conservative or surgical treatment of acromioclavicular dislocation. *J Bone Joint Surg* 1986; 68-A: 552-555.

- 7. L'Insalata JC, Warren R, Cohen S, Altchek D, Peterson M. A self- administered questionnaire for assessment of symptoms and function of the shoulder. *J Bone Joint Surg* 1997; 79-A: 738-747.
- **8.** Nadarajah R, Mahaluxmivala J, Amin A, Goodier DW. Clavicular hook-plate :complications of retaining the implant. *Injury* 2005; 36: 681-683.
- Rosenorn M, Pedersen B. A comparison between conservative and operative treatment of acute acromioclavicular dislocation. *Acta Orthop Scand* 1974; 45: 50-59.
- **10. Shoji H, Roth C, Chuinard R.** Bone block transfer of coracoacromial ligament in acromioclavicular injury. *Clin Orthop* 1986; 208: 272-277.
- 11. Sim E, Schwarz N, Höcker K, Berzlanovich A. Repair of complete acromioclavicular separations using the acromioclavicular hook plate. Clin Orthop 1995; 314: 134-142.
- **12. Weaver JK, Dunn HK.** Treatment of acromioclavicular injuries especially complete acromioclavicular separation. *J Bone Joint Surg* 1972; 54-A: 1187-1194.