

Acta Orthop. Belg., 2005, 71, 467-471

ORIGINAL STUDY

Distractible vertebral body replacement for the thoracic and lumbar spine

Benjamin Ulmar, Marcus Richter, Georg Kelsch, Balkan Cakir, Wolfhart Puhl, Klaus Huch

From Department of Orthopaedics, University of Ulm and Spine Center, St Joseph Hospital Wiesbaden, Germany

We retrospectively evaluated the results after corporectomy and vertebral body replacement in 40 patients with thoracic or lumbar spine collapse due to tumour osteolysis, unstable fractures, spondylodiscitis and Paget's disease. They underwent posterior transpedicular instrumentation followed 7 to 21 days later by vertebral body replacement with a distractible device, the "Obelisc" cage, filled up with autogenous/allogeneic bone graft. The mean residual kyphosis after surgery was only 13.8°. After a mean follow-up period of 16.3 months, there was a mean loss of correction of 1.1°. Perioperative complications occurred in 25 patients (62.5%); one died of septic schock, and the others were treated conservatively. Postoperatively, neurological improvement was noted in 8 patients. Using this in situ distractible vertebral body replacement system to achieve intraoperative stabilisation, neurological improvement and minimal postoperative displacement were achieved with an acceptable perioperative risk.

Keywords :spine ; vertebral body replacement.

INTRODUCTION

Vertebral body destruction can have various causes such as neoplastic osteolysis, fractures (osteoporotic and traumatic) and inflammatory diseases (spondylodiscitis and spondylitis) of the anterior column of the spine. Patients with spinal instability suffer from pain, immobilisation, kyphotic deformity and neurological deficits. Therefore, instability of the anterior column of the spine should be stabilised by restoration of the anterior spinal profile (8, 10).

Up to 70% of disseminated malignancies have metastases in the spine (12). The survival rates range from a few days to several years (1, 7, 22). Over the last decades, overall survival in cases with malignancy has improved owing to improved therapies, resulting in a higher number of patients presenting with advanced metastatic disease and bone destruction. The management strategy must take into account the prolonged survival. Radiotherapy plays an important role in spinal metastasis, but quadriparesis or paraparesis secondary to a pathological vertebral fracture often cannot be improved by irradiation alone (24). Especially in patients with malignant disease, vertebral body replacement may have to be considered in order to achieve immediate stability (3).

- Benjamin Ulmar, MD, Registrar.
- Georg Kelsch, MD, Registrar.
- Balkan Cakir, MD, Registar.
- Wolfhart Puhl, MD, Professor, Chairman.
- Klaus Huch, MD, Associate Professor.
- Department of Orthopaedics, University of Ulm, Germany.Marcus Richter, MD, Associate Professor, Chairman.
- *Spine Center, St Joseph Hospital Wiesbaden, Germany.*

Correspondence : Benjamin Ulmar, Rehabilitation Hospital Ulm (RKU), Department of Orthopaedics, University of Ulm, Oberer Eselsberg 45, D-89081 Germany.

E-mail : benjamin.ulmar@medizin.uni-ulm.de.

^{© 2005,} Acta Orthopædica Belgica.

Spine fractures Magerl type B or C (*18*), often complicated by spinal compression or secondary posttraumatic kyphosis, can benefit from an anterior approach for spinal decompression and restoration of the anterior column by interposition of a bone-filled titanium cage (*4*). Following single posterior instrumentation, 90% of the resulting forces will be transferred to the implant (*19*), which may result in implant failure and segmental kyphosis. Stoltze and Harms found secondary kyphosis of 8-20° in 70% of those patients undergoing single posterior instrumentation after vertebral fractures (*25*).

Spondylodiscitis can be treated conservatively in most cases. In selected cases with an unstable defect, an anterior-posterior surgical approach may be indicated with radical debridement, posterior instrumentation and anterior reconstruction with autologous bone (14), but the successful use of bone-filled cages is also reported (25, 26).

We present our first clinical and radiological results with a vertebral body replacement system in patients with spinal instability of various origins.

PATIENTS AND METHODS

Between November 2002 and November 2004, 40 patients with spinal instability of various origins underwent surgery for vertebral body replacement and stabilisation . Preoperative assessment included neurological examination, radiographs, magnetic resonance imaging (MRI) and computer tomography (CT) of the affected vertebrae. Postoperatively, radiological checks were performed to confirm correct implant position and subsequently CT scans to confirm fusion of the diseased area.

There were 26 men and 14 women. Their mean age was 56.9 ± 17.2 years (range : 20.5-82.7). The lesion was in the thoracic region in 16 cases, in the lumbar region in 23 and at the lumbo-sacral spine in one case. In total, 49 vertebral bodies were replaced. Vertebral body replacement was performed in 32 patients for one single vertebra, in 7 patients for two adjacent vertebrae and in one patient for three adjacent vertebrae.

Eighteen patients underwent surgery for a traumatic collapse, 10 for an osteoporotic fracture, 6 for malignancy, 5 for spondylodiscitis wih a massive defect not treatable by conservative means, and one for Paget's disease. Malignant lesions included two plasmocytomas, one B-cell-lymphoma, one low-grade malignant nerve-

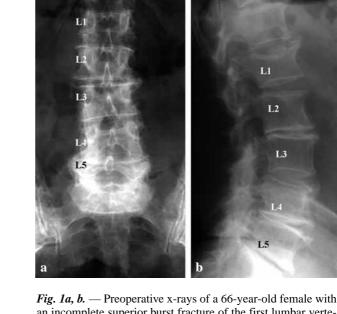

Fig. 1a, b. — Preoperative x-rays of a 66-year-old female with an incomplete superior burst fracture of the first lumbar vertebra and subluxation of the facet joints (type B 1.2.3 according to Magerl *et al.* (18)). No neurological deficits.

root tumour with infiltration and two metastases (bronchial carcinoma and tubular carcinoma).

A posterior transpedicular screw fixation of the neighbouring vertebrae was first performed in all cases, followed 7 to 21 days later by anterior reconstruction with an Obelisc[®] titanium cage (Ulrich, Spinal implants, Ulm, Germany) (fig 4, 5). This titanium system consists of one central cylindrical element and two attachments, available in different sizes and angles, with sharp teeth on their edges to avoid loosening. Distraction is achieved with a bevel gear drive unit, and is subsequently locked with a screw. Autologous or allogeneic/autologous bone graft was added in the cage in all cases. In 5 patients, the Obelisc system was supplemented with an additional antero-lateral plate-screw system MACS[®] (Aesculap, Tuttlingen, Germany).

The average follow-up period was 16.3 ± 5.2 months (range : 3.3 - 24.5). Clinical and radiological examinations were performed postoperatively and after 3, 6, 12 and 18 months. The local angulation (α) was measured between the endplates of the adjacent vertebrae (fig 4). The physiological segmental angulation served as a reference (2).

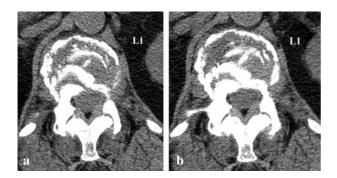

Fig. 2a, b. — Preoperative CT at the level of L1 of the same patient : Traumatic incomplete superior burst fracture of L1, the endplate of the vertebra is totally destroyed, the posterior wall is involved.

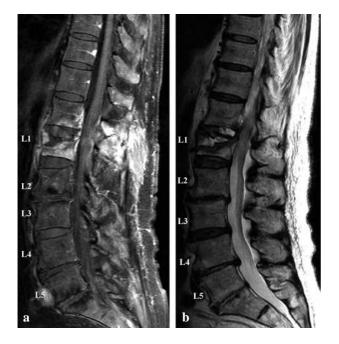

Fig. 3a, b. — Preoperative MRI (T1 and T2 Weighting) of the lumbosacral spine of the same female patient : Incomplete superior burst-fracture of the first lumbar vertebra. The posterior elements are ruptured ; the endplate is destroyed, including the posterior wall.

RESULTS

The average operation duration for all patients was 140.4 ± 65.0 minutes (range : 62 - 420). The mean intraoperative blood loss was 962.5 ± 1009.3 ml (range : 100 - 6000); the mean post-operative blood loss was 440.8 ± 476.6 ml (range : 50 - 2100).

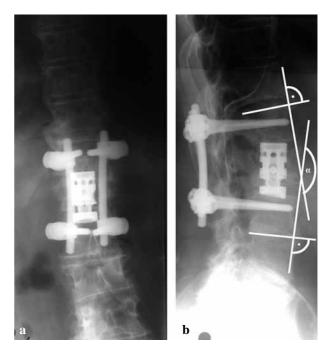

Fig. 4a, b. — First postoperative x-rays of the same patient : The destroyed first lumbar vertebra is replaced by the Obelisc cage system. The α -angle determines the local kyphosis (angle between the endplates of the two adjacent vertebrae).

Eight patients (20%) showed neurological improvement according to Frankel's scale (11) as shown in table I; none deteriorated.

After surgery, the patients stayed 5.1 ± 5.3 days (range : 1 - 24) in the intensive care unit. The total hospital stay was 62.3 ± 64.2 days (range : 7 - 265).

The local kyphosis was reduced to a mean value of $13.8 \pm 10.5^{\circ}$ (range : $2.4 - 46.3^{\circ}$). Loss of correction occurred mainly during the first 3 months ; at final follow-up, it amounted to an average value of $1.1 \pm 3.4^{\circ}$ (range : $-7.3 - 7.5^{\circ}$) for the group as a whole, 0.7° in osteoporotic fractures, 1° in traumatic fractures, 1.2° in Paget's disease, 1.5° in pathological fractures due to malignancy and 1.6° in spondylodiscitis.

Complications : one patient died of septic shock ; 19 had a urinary infection, 6 developed bedsores, 5 respiratory insufficency, 5 pleural effusion, 2 deep venous thrombosis, 2 lung atelectasis, one haemothorax ; wound haematoma and wound dehiscence were noted in one patient each.

Table I. — Neurological status according to Frankel *et al* (11) preoperatively and after vertebral body replacement in all patients (n = 40)

Neurological evolution according to Frankel <i>et al</i> (11)		Postoperative				
Preoperative		А	В	C	D	E
А	6	5		1		
В	0					
C	5			3	1	1
D	9				4	5
Е	20					20
Total	40	5	0	4	5	26

DISCUSSION

Several conditions lead to spinal instability due to vertebral body collapse or destruction.

In traumatic fractures, depending on the defect size, an autogenous bone transplant or a cage filled with bone graft can be inserted to restore the anterior column. Dimar et al (9) used an autologous strut graft from the iliac crest in 84 patients, in combination with posterior instrumentation and fusion. They reduced the kyphosis to 14° but they lost 7° correction at final review, after a mean of 41 months, which is definitely more than the loss of correction noted in this study (1°) , however after a longer follow-up period. Hollowell et al (13) tested the load to failure of titanium cages, tricortical iliac crest grafts and others, mounted on human cadaveric vertebrae : the titanium cages had the highest strength under load. These in vitro data do not allow for definitive conclusions. Transpedicular injection of hydroxypatite might become a simpler alternative.

In *osteoporotic fractures*, conservative treatment may also be considered, as well as vertebroplasty or kyphoplasty, which appear as promising alternatives (23).

In *malignant vertebral destruction*, surgery should be more or less extensive depending on the estimated life expectancy of the patient. With regard to spinal stability, anterior vertebral body replacement with a cage is superior to the single posterior instrumentation (20), but it should be reserved for patients with a life expectancy above

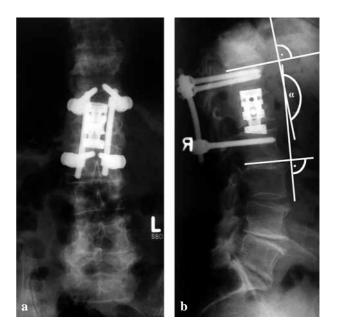

Fig. 5a, b. — Postoperative x-rays of the same patient 18 months postoperatively : The loss of correction is shown by the increased local kyphosis (α).

12 months. For patients with a worse prognosis, posterior instrumentation alone may be of use to reduce pain and neurological deficits (5, 10, 16).

Most cases of *spondylodiscitis* heal with antibiotic therapy, but large defects may be an indication for surgery. After radical debridement of the affected vertebra, some authors prefer to fill the defect with autologous or allogeneic cancellous bone (14), while others use titanium cages filled with bone grafts (25, 26), as was done in this series.

Well-fitting spacers leading to evenly distributed load transmission between the spacer and the supporting vertebrae can provide immediate stability. PMMA cylinders provide such an equal load transmission, but they bear a high risk of dislocation (6). Harms cages achieve close contact between grafts and supporting bone, but anterior distraction is necessary before implant insertion, imposing an unfavourable load on the vertebral screws (13). On the contrary, the Obelisc system is distractible *in situ*, and does not require the use of a supplementary distraction device. In situ distractibility was also seen as an advantage by Knop *et al* (17). Moreover, the Obelisc cage has spikes, the importance of which was stressed by Morlock *et al* (21) in a study on human cadaver specimens. Kluba and Giehl (15) used a comparable device (VBR^{R.} Ulrich Spinal Implants, Ulm, Germany), also distractable *in situ*, and supplemented by posterior instrumentation, but filled up with PMMA. Their results were quite comparable to ours, with 0.9° loss of correction after 16 months ; however, they used a slightly different method of evaluation.

CONCLUSION

In situ distractible vertebral body replacement systems allow for a stable customised restoration of the anterior column of the spine. Spikes prevent loosening of the cage. However, posterior instrumented distraction and transpedicular injection of hydroxyapatite might become a serious challenge.

REFERENCES

- **1. Bauer HC, Wedin R.** Survival after surgery for spinal and extremity metastasis. Prognostication in 241 patients. *Acta Orthop Scand* 1995; 66 : 143 -146.
- **2. Bernhardt M, Bridwell KH.** Segmental analysis of the sagittal plane alignment of the normal thoracic and lumbar spines and the thoracolumbar junction. *Spine* 1989; 14: 717 721.
- **3.** Bhat AL, Lowery GL, Sei A. The use of titanium surgical mesh-bone graft composite in the anterior thoracic or lumbar spine after complete or partial corporectomy. *Eur Spine J* 1999 ; 8 : 304-309.
- 4. Blauth M, Lange UF, Knop C *et al.* Wirbelfrakturen im Alter und ihre Behandlung. *Orthopäde* 2000; 29 : 302-317.
- Böhm P, Huber J. The surgical treatment of bony metastases of the spine and limbs. *J Bone Joint Surg* 2002; 84-B: 521-529.
- 6. Chen LH, Chen WJ, Niu CC *et al.* Anterior reconstructive spinal surgery with Zielke instrumentation for metastatic malignancies of the spine. *Arch Trauma Surg* 2000; 120: 27-31.
- 7. Cortet B, Cotton A, Boutry N. Percutaneous vertebroplasty in patients with osteolytic metastases or multiple myeloma. *Rev Rheum Engl* 1997; 64: 177-183.
- **8.** Cybulski GR, Douglas RA, Meyer PR *et al.* Complications in three-column cervical spine injuries requiring anterior-posterior stabilisation. *Spine* 1992 ; 17 : 253-256.
- Dimar JR, Wilde PH, Glassman SD et al. Thoracolumbar burst fractures treated with combined anterior and posterior surgery. Am J Orthop 1996; 25: 159-165.
- 10. Dominkus M, Krepler P, Schwameis E et al. Operative

therapy of spine metastasis. Orthopäde 1998; 27: 282-286.

- **11. Frankel HG, Hancoek DO, Hyslop G** *et al.* The revalue of postural reduction in the initial management of closed injuries of the spine with paraplegia and tetraplegia. *Paraplegia* 1979; 7: 179-192.
- **12. Harrington KD.** Orthopedic surgical management of skeletal complications of malignancy. *Cancer* 1997; 80: 1614-1627.
- **13. Hollowell JP, Vollmer DG, Wilson CR** et al. Biomechanical analysis of thoracolumbar interbody constructs. *Spine* 1996; 21: 1032-1036.
- 14. Klockner C, Valencia R. Sagittal alignment after anterior debridement and fusion with or without additional posterior instrumentation in the treatment of pyogenic and tuberculous spondylodiscitis. *Spine* 2003; 28: 1036-1042.
- **15. Kluba T, Giehl JP.** Distractible vertebral body replacement in patients with malignant vertebral destruction of osteoporotic burst fractures. *Int Orthop* 2004 ; 28 :106-109.
- **16. Kluger P, Korge A, Scharf HP.** Strategy for treatment of patients with spinal neoplasms. *Spinal Cord* 1997 ; 35 : 429-436.
- Knop C, Lange U, Bastian L et al. Vergleichende biomechanische Kompressionsversuche mit einem neuen Wirbelkörperersatzimplantat. Unfallchirurg 2001; 104: 25-33.
- Magerl F, Aebi M, Gertzbein SD et al. A comprehensive classification of the thoracic and lumbar injuries. Eur Spine J 1994; 3: 184-201.
- **19. Matthies W, Biedermann L.** Biomechanical analysis of the loard-sharing principle using TSR and the MOSSdevice. *Poster exhibition. Int. Meeting on Advanced Spine Techniques*, Münich, 1994.
- 20. Merk H, Koch H, Liebau C et al. Vertebral Replacement with Harms' titanium cage in spinal metastases. Z Orthop 2000; 138: 169-173.
- **21. Morlock M, Strandborg J, Sellenschloh K** *et al.* Migration Characteristics and primary stability of vertebral body replacement systems in combination with dorso lumbar spondylodeses. *Orthopäde* 2002; 31: 514-521.
- O'Connor MI, Currier BL. Metastatic disease of the spine. Orthopedics 1992; 15: 611-620.
- **23.** Rhyne A, Banit D, Laxter E *et al.* Kyphoplasty : Report of eighty-two thoracolumbar osteoporotic vertebral fractures. *J Orthop Trauma* 2004 ; 18 : 294-299.
- **24. Siegal T. Siegal T.** Surgical decompression of anterior and posterior malignant epidural tumours compressing the spinal cord : a prospective study. *Neurosurgery* 1985 ; 17 : 424-432.
- Stoltze D, Harms J. Kombinierte Stabilisierungsverfahren an der thorako-lumbalen Wirbelsäule. Osteosyn Intern 1998; 6: 157-171.
- 26. Stoltze D, Harms J. Surgical treatment of bacterial spondylitis or spondylodiscitis. *Osteosyn Intern* 1997; 5:

Acta Orthopædica Belgica, Vol. 71 - 4 - 2005